Clinical Image | Vol 1 Iss 1

Portal Cavernoma

Suzanne Rita AUBIN IGOMBE^{1*}, Wilson BIZIMANA¹, Yaotse Elikplim NORDJOE², Hounayda JERGUIGUE², Rachida LATIB³ and Youssef OMOR⁴

¹MD, Resident in Radiology, Department of Radiology, Oncology National Institute, UHC Ibn Sina, Rabat, Morocco ²MD, Specialist in Radiology, Department of Radiology, Oncology National Institute, UHC Ibn Sina, Rabat, Morocco ³Professor, Chief of the Radiology Department, Oncology National Institute, UHC Ibn Sina, Rabat, Morocco ⁴Professor, Department of Radiology, Oncology National Institute, UHC Ibn Sina, Rabat, Morocco

*Corresponding author: Igombe SRA, MD, Resident in Radiology, Department of Radiology, Oncology National Institute, UHC Ibn Sina, Rabat, Morocco, Tel: +212 655396895; E-mail: sueaubin1986@gmail.com

Received: November 01, 2020; Accepted: November 10, 2020; Published: November 17, 2020

Keywords: Portal cavernoma; Portal vein thrombosis; CT scan

Picture Comment

A 60-years-old patient with a history of a rectal adenocarcinoma treated by chemotherapy, has developed a paraneoplastic portal thrombosis, known for a few months. The patient is referred to us for a thoraco-abdomino-pelvic computed tomography scan as part of his usual follow-up. it was noted a replacement of the portal vein by multiple serpiginous vascular structures compatible with a portal cavernoma, associated with a hypertrophy of the segment IV (FIG. 1).

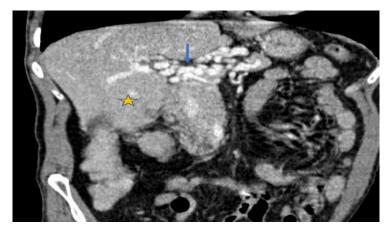

FIG. 1. Coronal CT scan, portal phase: replacement of the portal vein by multiple serpiginous vascular structures compatible with a portal cavernoma (blue arrow). It was associated with a hypertrophy of the segment IV (orange star).

Citation: Igombe SRA, Bizimana W, Nordjoe YE, et al. Portal Cavernoma. Clin Med Images Open Access. 2020;1(1):101. ©2020 Yumed Text.

Portal cavernoma occurs between 1 week to 1 year after a thrombosis of the portal vein if the latter is not revascularized. The collateral veins assuming the vascularization of the hepatic parenchyma expand and become serpiginous. It is associated with modifications in the shape of the liver, in particular an atrophy of the left lobe of the liver (segment II and III) and a hypertrophy of the segments IV and I.